

TJVR 2022; 6 (2): 43-52

Turkish Journal of Veterinary Research

https://dergipark.org.tr/tr/pub/tjvr e-ISSN: 2602-3695



Determination of the effects of Chia (*Salvia hispanica L.*) oil and dandelion (*Taraxacum Officinale*) extract on tumor necrosis factor- α (TNF- α) and interleukin 6 (IL-6) release in liver tissue of diabetic rats

Şükran Yediel Aras¹[®] Pınar Aksu Kiliçle²[®] Sevda Eliş Yildiz¹[®] Erhan Uluman²[®] Buket Bakir³[®] Ebru Karadağ Sari⁴[®] Serpil Dağ⁵[®]

¹ Department of Midwifery, Faculty of Health Sciences, Kafkas University, Kars, Türkiye.
 ² Department of Biology, Faculty of Arts and Sciences, Kafkas University, Kars, Türkiye.
 ³ Department of Histology and Embryology, Faculty of Veterinary Medicine, Namık Kemal University, Tekirdağ, Türkiye.
 ⁴ Department of Histology and Embryology, Faculty of Veterinary Medicine, Kafkas University, Kars, Türkiye.
 ⁵ Department of Pathology, Faculty of Veterinary Medicine, Kafkas University, Kars, Türkiye.

Correspondence: Şükran Yediel Aras (s.yediel@hotmail.com)

Received: 09.03.2022 Accepted

Accepted: 06.06.2022

ABSTRACT

Objective: This study aimed to investigate the effects of Chia (*Salvia hispanica L.*) oil and Dandelion (*Taraxacum Officinale*) extract on Tumor Necrosis Factor- α (TNF- α) and Interleukin 6 (IL-6) release in liver tissue of diabetic rats.

Materials and Methods: Experimental groups were created as control, sham, chia, dandelion, diabetes (DM), diabetes+chia (DC), and diabetes+dandelion (DD). Body weight and blood glucose measurements were taken on the 1st, 3rd, and 17th days of the study and evaluated statistically. A one-way ANOVA test was performed to determine the differences between the groups. The Duncan test was used to compare significant differences between groups. At the end of the study, Masson's trichrome staining and Hematoxylin-Eosin staining were employed for histological examinations of liver tissues, and the distribution of TNF- α and IL-6 was examined by applying the Streptavidin-biotin peroxidase method.

Results: It was determined that body weight and blood glucose measurements were significantly decrease for the DC group compared to other groups. Immunoreactivity of TNF- α and IL-6 was found to decrease in DC and DD groups at close to the control levels.

Conclusion: Based on our results, it was thought that the use of chia and dandelion in diabetes may contribute to the alleviation of disease-related complications by having a positive effect on proinflammatory cytokine levels.

Keywords: Chia, Dandelion, Diabetes mellitus, IL-6, TNF- α

INTRODUCTION

Diabetes is a chronic disease characterized by the absence of insulin production (Type 1 diabetes) or the development of insulin resistance (Type 2 diabetes and gestational diabetes) (WHO, 1999). The most common causes of diabetes are hereditary and environmental causes. The most obvious symptom of this disease is that blood glucose levels are higher than normal (Tierney et al., 2002). The World Health Organization (WHO) reported that there were approximately 422 million diabetics worldwide in 2014. It has been noted that most of the increase in the number of diabetes patients is in developing low- and middle-income countries. WHO data of 2016 show that diabetes ranks fourth in deaths due to 'non-infectious diseases' with a death rate of 1.6 million. It has been reported that diabetes directly caused 1.5 million deaths in 2019 (WHO, 2020; WHO, 2021).

Cytokines are soluble proteins or glycoproteins that regulate the relationships of immune system cells with each other in both the natural and specific immune response (Köklüdağ, 1999; Manuel et al., 1999). Cytokines have been reported to play a role in the development of many chronic complications, including neurological and vascular lesions, in patients with diabetes (Shanmugam et al., 2003). Tumor necrosis factor-alpha (TNF- α), one of the cytokines, is a protein released from alveolar macrophages, monocytes, neutrophils, and lymphocytes (Martinet et al., 1988; Sung et al., 1988; Djeu et al., 1990). Interleukin-6 (IL-6), on the other hand, is a cytokine released by monocytes, alveolar macrophages, endothelial cells, fibroblasts, B and T cells (Kotloff et al., 1990; Zitnik et al., 1993).

Chia is an annual herbaceous plant from the mint family (*Labiatae*). Chia, a plant that grows annually in an area extending from western Mexico to northern Guatemala, grows in the temperature range of 15-30 degrees and needs a high amount of precipitation. Chia use has been reported to have positive effects in cases such as weight loss, obesity, and diabetes (Ayerza and Mealla, 1993; Vuksan et al., 2017). Dandelion is a plant in the genus *Taraxacum* and is a member of the *Asteraceae* family. It has been used as a medicinal plant for many years. Dandelion use is beneficial in relieving type 2 diabetes, blisters, spleen, and liver complaints (Alarcon-Aguilara et al., 1998; Honek et al., 2011).

It is known that cytokines such as TNF- α and IL-6 are associated with the development of complications in patients with diabetes. It is also suggested that chia and dandelion plants may have a positive effect on diabetes. Therefore, the view that alternative treatments can be developed in the treatment of diabetes and its complications forms the basis of this study. This study aims to reveal the effects of Chia (Salvia hispanica L.) oil and Dandelion (Taraxacum Officinale) extract on the liver tissue of rats with experimental diabetes and on TNF- α and IL-6, which are pro-inflammatory cytokines, by immunohistochemical methods.

MATERIALS and METHODS

Ethical approval was obtained from the Animal Experiments Local Ethics Committee of Kafkas University for the study (Project No: KAU HADYEK/2019-027). The animals used in the study were obtained from the Experimental Animals Unit of Kafkas University.

Materials

This study was designed as a future-oriented experimental study. Forty-nine 3-month-old *Spraque dawley* male rats were used in the study. Rats were housed in standard cages at an ambient temperature of 22±2°C, 12 hours of light, 12 hours of dark environment, and fed as *ad-libitum*. The study was carried out following the principles of the International Declaration of Helsinki. All rats were weighed before experimental rats were grouped. Experimental groups were created from randomly selected rats so that each group had 7 rats.

Methods

Experimental rats were grouped as follows:

1. Control group (n:7): No application was made to rats in this group. They were fed only rat feed.

2. Sham group (n:7): A single dose of sodium citrate solution 50 mg/kg intraperitoneal (i.p.) was administered to rats in this group.

3. Chia Group (n:7): Chia oil (naturaoil, barcode no: 8-697589-643265) was administered as 1ml/ kg by oral gavage for 14 days to rats in this group (Baş et al., 2016).

4. Dandelion Group (n:7): 2.4 g/kg dandelion extract (Kale natural herbal products, serial no: LE 487) was administered to rats in this group by oral gavage for 14 days (Cho et al., 2002).

5. Diabetes group (DM) (n:7): The rats in this group were administered a single dose of streptozotocin (STZ) (50 mL citric acid+40 mL disodium was dissolved in hydrogen phosphate buffer solution and set to pH: 4.5) 50 mg/kg i.p., and rats with a blood glucose value of 200 mg/dL were considered diabetic.

6. Diabetes+Chia Group (DC) (n:7): A single dose of streptozotocin (STZ) (50 mL citric acid + 40 ml disodium hydrogen phosphate was dissolved in buffer solution and set to pH: 4.5) 50 mg/kg i.p. was administered to the rats in this group and diabetes was created. Then 1 mL/kg chia oil was administered by oral gavage for 14 days. 7. Diabetes+Dandelion Group (DD) (n:7): The rats in this group were administered a single dose of streptozotocin (STZ) (50 mL citric acid+40 mL disodium hydrogen phosphate was dissolved in buffer solution and set to pH: 4.5) 50 mg/kg i.p. and diabetes was created. Then the dandelion extract was applied as 2.4 g/kg through oral gavage for 14 days.

At the end of the study, liver tissues were taken from the rats under deep anesthesia and fixed in a 10% solution of formalin for histological and immunohistochemical examinations. It was then blocked in paraffin by undergoing routine histological tissue follow-up procedures.

Body Weight Measurement

The weights of all rats were measured on the first day of the study, 72 hours after STZ administration, and after 8 hours of fasting at the end of the experiment.

Determination of Blood Glucose Levels

To determine fasting blood glucose levels, blood samples were taken from the tail vein of rats before starting the STZ administration and after 72 hours starving period following STZ administration and after 8 hours of fasting at the end of the study and measured with a glucometer (Yasee, GLM-76, Taiwan).

Histological Investigations

Masson's trichrome staining technique and Hematoxylin-Eosin staining were performed to examine the general structure of liver tissue in the sections taken from paraffin blocks.

Immunohistochemistry

Slides in which tissue sections were taken were coated with chromium-alum gelatin, and the Streptavidin-biotin peroxidase method was applied to the sections. PBS (0.1 M, pH, 7.2) buffer was used for all washing operations during the immunohistochemical procedure. The sections were incubated for 15 minutes at 3% H2O2 prepared at 0.1 m PBS and boiled in citrate buffer solution at 800 watts in a microwave oven for 10 minutes. It was then incubated for 10 min with a Large Volume Ultra V Block solution. TNF- α (Santa Cruz-sc52746) primary antibody (1/500 dilution) and IL-6 (Biorbty-orb651448) primary antibody (1/200 dilution) were applied to the sections at room temperature and in a humid environment for 1 hour. After that, Biotinylated Goat Anti B Polyvalent solution and Streptavidin Peroxidase solution were applied at room

30 temperature for minutes. DAB-H₂O₂ (Diaminobenzidine-Hydrogen Peroxide) Substrate solution was added for chromogen application. Modified Gill III hematoxylin solution was used contrast staining. All procedures were for performed exactly without adding primary antibodies to the sections held in PBS to determine whether immunoreactivity was specific. For immunohistochemical assessment, staining properties and density of target cells were taken into account. The assessment was carried out by two independent observers. Semi-quantitative scoring was made from 0 to 3 based on no reaction (0), weak reaction (1), moderate reaction (2), strong reaction (3). All prepared sections were evaluated and photographed under a light microscope (Olympus BX51, Olympus Optical Co. Osaka, Japan).

Statistical Analysis

SPSS (20.0) packaged software was used to evaluate the data obtained in the study. A one-way ANOVA test was performed to determine the differences between the groups. The Duncan test was used to compare significant differences between groups. The results were expressed as mean ± standard deviation (SD). Also, a p-value <0.05 was considered statistically significant.

RESULTS

Body Weight Results

According to the body weight measurement days (1, 3, and 17 days), there was no statistically significant difference in the comparison made within the groups (p>0.05) (Table 1). A statistically significant difference was found in the comparison between the groups at 1, 3, and 17 days (p<0.05) (Table 2, Figure 1). Especially, in the 17-day DC group, it was noted that the weights decreased significantly compared to other groups.

Fasting Blood Glucose Results

A fasting blood glucose assessment was performed on days 1, 3, and 17. It was found that there was a statistically significant difference in the comparison made within the groups in these days (p<0.05) (Table 3). Especially, on the 3rd day of the study, it was determined that fasting blood sugar values increased in DM, DC, DD groups. Fasting blood glucose values were compared between groups on days 1, 3, and 17; there was a statistically significant difference in DM, DC, DD groups on day 3, and DM and DD groups on day 17 (p<0.05) (Table 4, Figure 2).

Table 1. Evaluation of body weights within the groups.

			-	-			
Days	Control	Sham	DM	Chia	DC	Dandelion	DD
	(gr)						
1 st day	257.71±45.04	258.42±21.85	276±34.45	285.57±18,33	230±25.35	280.57±52.95	282±42.22
3 rd day	264.28±42.75	264.71±22.10	280.71±42.84	292.57±20,31	214.57±26.04	296.85±48.35	290.14±32.52
17 th day	271.71±45.40	272.28±40.38	296.57±40.31	304.85±23,91	207.14±56.81	32757±42.90	265.14±15.39
р	0.842	0.683	0.6	0.246	0.545	0.208	0.351

Table 2. Evaluation of body weights between the groups.

Days	Control (gr)	Sham (gr)	DM (gr)	Chia (gr)	DC (gr)	Dandelion (gr)	DD (gr)	р
1 st day 25	57.71±45.04ª	258.42±21.85 ^a	276±34.45 ^b	285.57±18.33 ^b	230±25.35ª	280.57±52.95 ^b	282±42.22 ^b	0.07
3 rd day 26	64.28±42.75ª	264.71±22.10 ^a	280.71±42.84ª	292.57±20.31ª	214.57±26.04b	296.85±48.35ª	290.14±32.52ª	0.001
17 th day 22	71.71±45.40ª	272.28±40.38ª	296.57±40.31 ^{ac}	304.85±23.91 ^{ac}	207.14±56.81 ^b	327.57±42.90°	265.14±15.39ª	0.000

a, b, c: There is a statistically significant difference between the means shown with different letters on the same line (p<0.05).

Table 3. Evaluation of fasting blood glucose measurements within the groups.

Days	Control	Sham	DM	Chia	DC	Dandelion	DD
	(mg/dl)	(mg/dl)	(mg/dl)	(mg/dl)	(mg/dl)	(mg/dl)	(mg/dl)
$1^{st} day$	77.43±6.80	77.86±3.98	79.86±6.26	84.57±11.16	87.86±13.01	77.29±2.98	83.14±5.49
3 rd day	96.57±14.06 ^b	96.43±4.86 ^b	406.57±109.07 ^b	95.71±12.63ª	300.57±78.02 ^b	78.29±2.50ª	465.14±54.91 ^b
17 th day	83.71±10.81ª	95±8.16 ^b	320.86±76.43 ^b	78.28±6.18 ^b	135.43±28.51ª	86.43±13.14ª	256.29±80.37°
р	0.01	0.000	0.000	0.018	0.000	0.086	0.000

a, b, c: There is a statistically significant difference between the means indicated by different letters in the same column (p<0.05).

Table 4. Evaluation of fasting blood glucose measurements between the groups.

Days	Control	Sham	DM	Chia	DC	Dandelion	DD	р
	(mg/dl)	(mg/dl)	(mg/dl)	(mg/dl)	(mg/dl)	(mg/dl)	(mg/dl)	
1st day	77.43±6.80ª	77.86±3.98ª	79.86±6.26ª	84.57±11.16ª	87.86±13.01ª	77.29±2.98ª	83.14±5.49ª	0.1
3 rd day	96,.57±14.06ª	96,.43±4.86ª	406.57±109.07b	95.71±12.63ª	300.57±78.02°	78.29±2.50ª	465.14±54.91 ^b	0.000
17 th day	83.71±10.81ª	95±8.16 ^{ab}	320.86±76.43°	78.28±6.18ª	135.43±28.51 ^b	86.43±13.14 ^{ab}	256.29±80.37d	0.000

a, b, c: There is a statistically significant difference between the means shown with different letters on the same line (p<0.05).

Histopathological Results

No pathological findings were found in the liver tissue of rats in the control, sham, chia, and dandelion group (Figure 3). In addition to sinusoidal dilation and hyperemia in liver tissue of DM group rats, necrosis in hepatocytes was observed in some areas, also DC and DD groups had lower necrotic changes in hepatocytes compared to the DM group (Figure 4).

Immunohistochemical Results

TNF- α Immunoreactivity

TNF- α immunoreactivity were determined around the central veins in the liver tissue of rats a weak in

control, sham, chia, dandelion groups; strong in the DM group, and moderate in DC and DD groups (Figure 5).

IL-6 Immunoreactivity

IL-6 immunoreactivity was no detected in the control, sham, chia and dandelion groups. Strong IL-6 immunoreactivity in the DM group and moderate in the DC and DD groups were determined around the central veins (Figure 6).

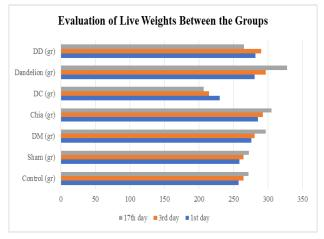

Figure 1. Evaluation of live weights between the groups.

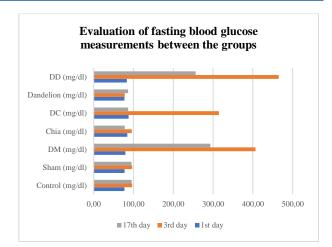

Figure 2. Evaluation of fasting blood glucose measurements between the groups.

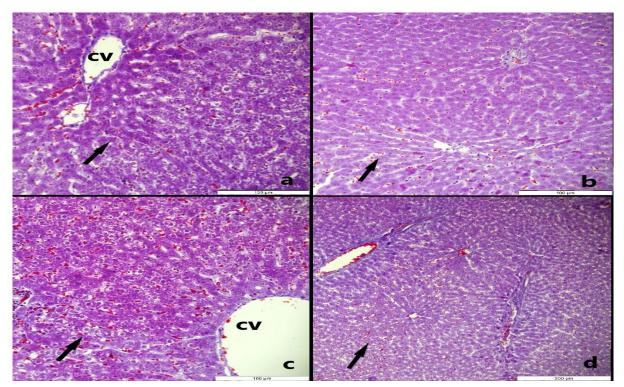

Figure 3. Rat liver tissue. a: Control, b: Sham, c: Chia, d: Dandelion. cv: Central vein, arrow: Hepatocytes. Masson's trichrome staining.

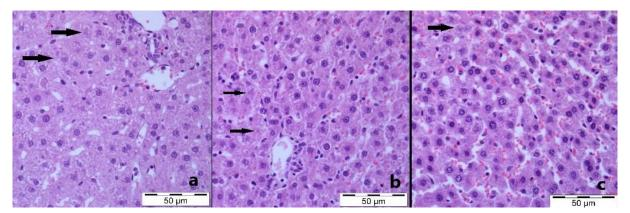

Figure 4. Rat liver tissue. a: Diabetes, b: DC, c: DD. Necrotic changes in hepatocytes (arrows). Hematoxylin-Eosin staining.

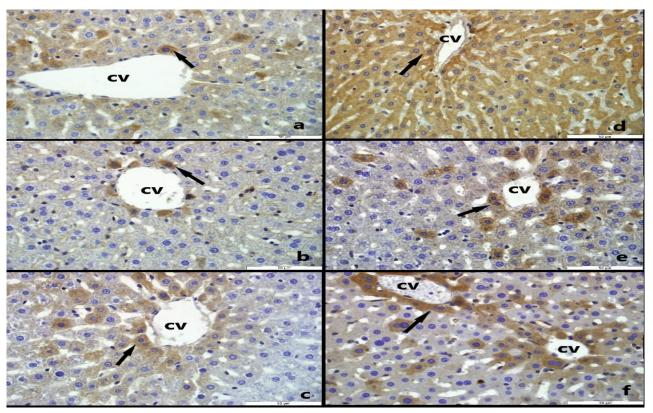

Figure 5. TNF- α immunoreactivity in rat liver tissue. a: Control, b: Chia, c: Dandelion, d: Diabetes, e: DC, f: DD. cv: Central vein, arrow: Hepatocytes. Bar: 50 μ m.

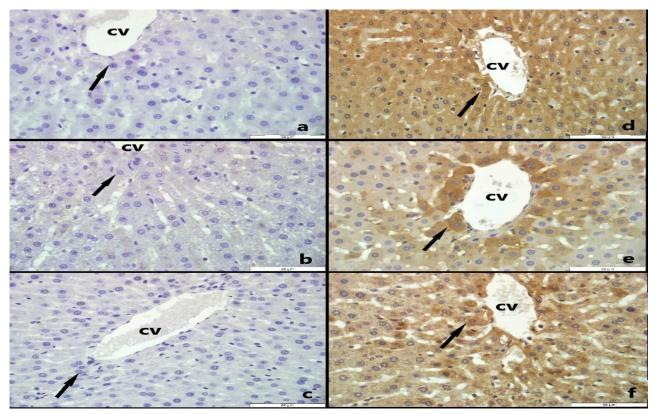

Figure 6. IL-6 immunoreactivity in rat liver tissue. a: Control, b: Chia, c: Dandelion, d: Diabetes, e: DC, f: DD. cv: Central vein, arrow: Hepatocytes. Bar: 50µm.

DISCUSSION

Chia has been reported to have positive effects on decreasing body weight, serum triglycerides, and high blood sugar values, and increasing highdensity lipoprotein levels (Ayerza and Coates, 2007; Guevara-Cruz et al., 2012). Long-term use of chia seeds in the diet has been shown to increase bone mineral content, as well as reduce lipid accumulation in the liver, and have a positive effect on intestinal muscle layers and crypt size morphology (Chani et al., 2018). A study conducted on obese rats found that consumption of chia seeds and chia oil did not reduce body weight increase and abdominal fat accumulation, but only improved glucose and insulin tolerance (Marineli et al., 2015a). It has been reported that dandelion administration in diabetic rats reduces cholesterol, triglycerides, malondialdehyde, blood glucose levels, and body weight levels, and increases serum HDL-cholesterol levels. Due to the mentioned characteristics, it has been suggested that dandelion may have positive effects on diabetes (Cho et al., 2002). At the end of the study, it was determined that body weight measurements and blood glucose levels significantly decreased especially in the DC group compared to rats in the DM and DD group. There was no significant difference between DM and DD groups in terms of body weight measurements and blood glucose levels. Our results suggested that Chia administration would have a positive effect, in particular, on controlling high blood sugar levels. In addition, we concluded that the duration of dandelion extract application may have different effects on the results.

Structural and functional disorders occur in the liver due to diabetes, and therefore glycogen and lipid metabolism is influenced (Levinthal and Tavill, 1999; Sanchez et al., 2000). As a result of diabetes, oxidative stress increases in many organs, especially the liver, also, bloating in hepatocytes, chromatin condensation, apoptotic bodies, and necrosis occur (Tolman et al., 2007; Manna et al., In rats with STZ-induced diabetes, 2010). degeneration and necrosis in hepatocytes in liver tissue, inflammatory cell infiltration in portal areas, fibrosis, and bile duct hyperplasia were observed (Yaman and Doğan, 2016). It has been suggested that the use of chia has positive effects on liver tissue in diseases such as non-alcoholic dyslipidemia, non-alcoholic steatohepatitis, and hepatocellular carcinoma (Fernandez-Martinez et al., 2019). The use of chia has been stated to have a

positive effect on preventing and normalizing dyslipidemia and hepatic steatosis. In addition, rats fed a high-fat diet containing chia seeds had a decrease in thiol, plasma catalase, and glutathione peroxidase levels, and an increase in liver glutathione reductase levels (Rossi et al., 2013; Marineli et al., 2015b). Dandelion has been reported to significantly inhibit lipid accumulation in the liver, reduce insulin resistance, and have positive effects in the prevention and treatment of non-alcoholic fatty liver disease (Davaatseren et al., 2013). In our study, sinusoidal dilation and hyperemia, as well as necrosis of hepatocytes in some areas, were observed in liver tissue of DM group rats. DC and DD group hepatocytes indicated lower levels of necrotic changes compared to DM group hepatocytes. Considering the changes observed in our study and the information in the literature, our results suggest that the use of chia and dandelion may be protective against damage to the liver caused by diabetes.

As a result of oxidative stress, the amount of ROS (reactive oxygen species) increases, and insulin resistance develops with the secretion of cytokines in high amounts from activated macrophages and monocytes. In Type 2 diabetes mellitus, insulin resistance increases along with inflammation associated with oxidative stress and activation of monocytes, and insulin secretion decreases due to the destruction of pancreatic island cells (Navarro-Gonzales and Mora-Fernandez, 2008; Elmarakby and Sullivan, 2012). Tumor necrosis factor- α is a proinflammatory cytokine34 released from myeloid cells as a result of activation of the MAPK (mitogen-activated protein kinase) and NFkB (nuclear factor-kB) signaling pathways. TNF- α is found mainly in human fat (adipose) tissue. TNF- α and TNF- α mRNA levels in adipose tissue increase in direct proportion to the level of obesity and hyperinsulinemia, and TNF- α levels decrease as a result of a decrease in adipose tissue due to weight loss (Hotamisligil et al., 1995; Kern et al., 1995). In addition, elevated serum TNF- α levels have been reported in patients with type 1 and type 2 diabetes. Because of this effect, it has been noted that TNF- α can be used to control diabetes and evaluate the pro-inflammatory immune response that develops in diabetes (Foss-Freitas et al., 2006). In a study that examined TNF- α expression and immunohistochemical distribution in chronic liver damage, TNF- α positive cells were rarely observed along sinusoids in the control group's hepatic

tissue, while immunoreactivity was not observed in hepatocytes (Orfila et al., 1999). A study conducted in diabetic rats indicated moderate immunoreactivity of TNF- α around the central veins in the liver tissue of control group rats, while strong immunoreactivity was reported in the diabetes mellitus group (Satin et al., 2016). In the study, moderate immunoreactivity of TNF- α was detected around the central veins in the control, chia, dandelion groups, and strong sham, immunoreactivity of TNF- α was detected in the DM group. It was also noted that chia and dandelion administration reduced the increased the immunoreactivity of TNF- α in diabetes mellitus.

Interleukin-6 is a proinflammatory cytokine that allows the differentiation of monocytes into macrophages (Chomarat et al., 2000). In addition, IL-6 increases insulin resistance and glucose transport in fat cells. Thanks to this effect, it has been reported that IL-6 may play a role in insulinstimulated glucose transport (Stouthard et al., 1996; Rotter et al., 2003). When both cytokine levels were evaluated together in diabetic rats, hepatic steatosis and degree of inflammation, serum TNF- α and IL-6 levels, hepatic TNF- α and IL-6 mRNA expression, immunoreactivity of TNF- α in liver tissue were significantly higher than in the control group (Zhang et al., 2009; Li et al., 2018). The determination that immunoreactivity of TNF- α and IL-6 was strong in the DM group and moderate in DC and DD groups suggests that chia and dandelion use may have positive effects on increased proinflammatory cytokine levels in diabetes.

CONCLUSION

The frequency of diabetes-related complications and its high death rates around the world also increases the importance of treating this disease. Natural-origin treatment methods for chronic diseases such as diabetes in developed and developing countries are gaining popularity due to fewer side effects. Many traditional medicines are made of medicinal plants, minerals, and organic substances. Therefore, chia and dandelion plants are also considered to be effective in the treatment of many diseases today. It is emphasized that some cytokines, such as TNF- α and IL-6, are effective in the proinflammatory response and may have positive effects on certain diseases that occur in the liver. In our study, we determined that Chia use was especially effective in lowering high blood

glucose, while chia and dandelion administration reduced TNF- α and IL-6 immunoreactivity in liver with diabetes. When tissue in rats our histopathological, immunohistochemical, and statistical results are evaluated together, we concluded that the use of chia and dandelion can have a positive effect on TNF- α and IL-6 levels and that these plants, which stimulate the proinflammatory response, can be used as a natural source of treatment for diabetes.

ACKNOWLEDGMENTS

Conflict of Interests: The authors declared that there is no conflict of interests

Financial Disclosure: This study was supported by Kafkas University Scientific Research Projects Coordination Unit (2019-TS-63).

Author's Contributions: ŞYA designed, collected, analyzed and interpreted experiments prepared the data and the article. ŞYA, PAK, SEY and EU performed the experiment. EKS designed the experiments, oversaw the project, and critically read the paper. SD performed histopathological examinations. All authors approved the final version of the published article.

ŞYA:Şükran Yediel Aras, PAK:Pınar Aksu Kiliçle, SEY:Sevda Eliş Yildiz, EU:Erhan Uluman, BB:Buket Bakir, EKS:Ebru Karadağ Sari, SD:Serpil Dağ

REFERENCES

- Alarcon-Aguilara FJ, Roman-Ramos R, Perez-Gutierrez S, *et al.* Study of the anti-hyperglycemic effect of plants used as antidiabetics. J Ethnopharmacol. 1998; 61(2):101-110.
- **Ayerza R, Coates JW.** Effect of dietary α -linolenic fatty acid derived from chia when fed as ground seed, whole seed and oil on lipid content and fatty acid composition of rat plasma. Ann Nutr Metab. 2007; 51(1):27-34.
- Ayerza R, Mealla AM. El Cultivo de la Chia en Mexico. Buenos Aires: Agropecuaria El Valle S.A Buenos Aires, (unpublished), 1993.
- **Baş H, Pandır D, Kalender S.** Furan-induced hepatotoxic and hematologic changes in diabetic rats: the protective role of lycopene. Arh Hig Rada Toksikol. 2016; 67:194-203.
- **Chani EMM, Pacheco SOS, Martinez GA, et al.** Long-term dietary intake of chia seed is associated with increased bone mineral content and improved hepatic and intestinal morphology in sprague dawley rats. Nutrients. 2018; 10(7):922.
- **Cho SY, Park JY, Park EM**, *et al.* Alternation of hepatic antioxidant enzyme activities and lipid profile in streptozotocin-induced diabetic rats by supplementation of dandelion water extract. Clinica Chimica Acta. 2002; 317:109-117.

- Chomarat P, Banchereau J, Davoust J, Palucka AK. IL-6 switches the differentiation of monocytes from dendritic cells to macrophages. Nat Immunol. 2000; 1(6): 510–514.
- Davaatseren M, Hur HJ, Yang HJ, et al. Taraxacum official (Dandelion) leaf extract alleviates high-fat diet-induced nonalcoholic fatty liver. Food Chem Toxicol. 2013; 58:30-36.
- Djeu JY, Serbousek D, Blanchard DK. Release of tumor necrosis factor by human polymorphonuclear leukocytes. Blood. 1990; 76:1405-1409.
- **Elmarakby AA, Sullivan JC.** Relationship between oxidative stress and inflammatory cytokines in diabetic nephropathy. Cardiovasc Ther. 2012; 30(1):49-59.
- Fernandez- Martinez E, Lira- Islas IG, Carino- Cortes R, et al. Dietary chia seeds (*Salvia hispanica*) improve acute dyslipidemia and steatohepatitis in rats. J Food Biochem. 2019; 43(9):e12986.
- Foss-Freitas MC, Foss NT, Donadi EA, Foss MC. In vitro TNFalpha and IL-6 production by adherent peripheral blood mononuclear cells obtained from type 1 and type 2 diabetic patients evaluated according to the metabolic control. Ann N Y Acad Sci. 2006; 1079:177-180.
- **Guevara-Cruz M, Tovar AR, Aguilar-Salinas CA**, *et al.* A dietary pattern including nopal, chia seed, soy protein, and oat reduces serum triglycerides and glucose intolerance in patients with metabolic syndrome. J Nutr. 2012; 142(1):64-69.
- Honek A, Martinkova Z, Saska P. Effect of size, taxonomic affiliation and geographic origin of dandelion (*Taraxacum agg.*) seeds on predation by ground beetles (Carabidae, Coleoptera). Basic Appl Ecol. 2011; 12(1):89-96.
- Hotamisligil GS, Arner P, Caro JF, Atkinson RL, Spiegelman BM. Increased adipose tissue expression of tumor necrosis factor alpha in human obesity and insulin resistance. J Clin Invest. 1995; 95:2409-2415.
- Kern PA, Saghizadeh M, Ong JM, *et al.* The expression of tumor necrosis factor in human adipose tissue: regulation by obesity, weight loss, and relationship to lipoprotein lipase. J Clin Invest. 1995; 95:2111-2119.
- Köklüdağ A. Sitokinler. In: Gümüşdiş G, Doğanavşargil E, eds. Klinik Romatoloji. İstanbul: Deniz Matbası; 1999. s.39-46.
- Kotloff RM, Little J, Elias JA. Human alveolar macrophage and blood monocyte interleukin-6 production. Am J Respir Cell Mol Biol. 1990; 3:497-505.
- Levinthal GN, Tavill AS. Liver disease and diabetes mellitus. Clinical Diabetes. 1999; 17(2):73-81.
- Li XW, Chen HP, He YY, *et al.* Effects of Rich-Polyphenols Extract of dendrobium loddigesii on anti-diabetic, antiinflammatory, anti-oxidant, and gut microbiota modulation in db/db mice. Molecules. 2018; 23:3245.
- Manna P, Das J, Ghosh J, Sil PC. Contribution of type 1 diabetes to rat liver dysfunction and cellular damage via activation of NOS, PARP, IkappaBalpha/NF-kappaB, MAPKs, and mitochondria-dependent pathways: Prophylactic role of arjunolic acid. Free Radic Biol Med. 2010; 48(11):1465-1484.
- Manuel SR, Bienvenu J, Whiche J. Cytokines. In: Burtis CA, Aschwood ER, eds. Tietz Textbook of Clinical Chemistry. 5th ed. Philadelphia: WB Sounders Company; 1999. p.541-616.

- Marineli RS, Lenquiste SA, Moraes EA, Maróstica MR. Antioxidant potential of dietary chia seed and oil (*Salvia hispanica L.*) in diet-induced obese rats. Food Res Int. 2015a; 76:666-674.
- Marineli RS, Moura CS, Moraes EA, Lenquiste SA, Lollo PCB, Morato PN, et al. Chia (Salvia hispanica L.) enhances HSP, PGC-1a expressions and improves glucose tolerance in dietinduced obese rats. Nutrition. 2015b; 31(5):740-748.
- Martinet Y, Yamauchi K, Crystal RG. Differential expression of the tumor necrosis factor/cachectin gene by blood and lung mononuclear phagocytes. Am Rev Respir Dis. 1988; 138:659-665.
- Navarro-Gonzales JF, Mora-Fernandez C. The role of inflammatory cytokines in diabetic nephropathy. J Am Soc Nephrol. 2008; 19(3):433-442.
- **Orfila C, Lepert LC, Alric L**, *et al.* Expression of TNF-alpha and immunohistochemical distribution of hepatic macrophage surface markers in carbon tetrachlorideinduced chronic liver injury in rats. Histochem J. 1999; 31(10):677–685.
- **Rossi AS, Oliva MA, Ferreira MR, Chicco A, Lombardo YB.** Dietary chia seed induced changes in hepatic transcription factors and their target lipogenic and oxidative enzyme activities in dyslipidaemic insulin-resistant rats. Br J Nutr. 2013; 109:1617-1627.
- Rotter V, Nagaev I, Smith U. Interleukin-6 (IL-6) induces insulin resistance in 3T3-L1 adipocytes and is, like IL-8 and tumor necrosis factor-alpha, overexpressed in human fat cells from insulin resistant subjects. J Biol Chem. 2003; 278(46):45777-45784.
- Sanchez SS, Abregu AV, Aybar MJ, Sánchez Riera AR. Changes in liver gangliosides in streptozotocin induced diabetic rats. Cell Biol Int. (2000; 24(12):897-904.
- Satin K, Petpiboolthai H, Anupunpisit V. Effect of Curcumin on characterization and localization of interleukin-13 and tumor necrosis factor-alpha in liver of diabetic rats. J Med Assoc Thai. 2016; 99 (8):187-195.
- Shanmugam N, Reddy MA, Guha M, Natarajan R. High glucose-induced expression of pro-inflammatory cytokine and chemokine genes in monocytic cells. Diabetes. 2003; 52:1256-1264.
- Stouthard JML, Oude Elferink RPJ, Sauerwein HP. Interleukin-6 enhances glucose transport in 3T3-L1 adipocytes. Biochem Biophys Res Commun. 1996; 220(2):241-245.
- Sung SS, Bjorndahl JM, Wang CY, Kao HT, Fu SM. Production of tumor necrosis factor/cachectin by human T cell lines and peripheral blood T lymphocytes stimulated by phorbol myristate acetate and anti-CD3 antibody. J Exp Med. 1988; 167:937-953.
- Tierney LM, McPhee SJ, Papadakis MA. Current Medical Diagnosis & Treatment. New York: Lange Medical Books/McGraw-Hill; 2002. p.1203-1215.
- **Tolman KG, Fonseca V, Dalpiaz A, Tan MH.** Spectrum of liver disease in type 2 diabetes and management of patients with diabetes and liver disease. Diabetes Care. 2007; 30(3):734-743.
- Vuksan V, Jenkins AL, Brissette C, et al. Salba-chia (Salvia hispanica L.) in the treatment of overweight and obese patients with type 2 diabetes: A double-blind randomized controlled trial. Nutr Metab Cardiovasc Dis. 2017; 27(2):138-146.

- World Health Organization (WHO). Definition, diagnosis and classification of diabetes mellitus and its complications: report of a WHO consultation. Part 1, Diagnosis and classification of diabetes mellitus. World Health Organization. 1999. Available at: https://apps.who.int/iris/handle/10665/66040 Accessed April 25, 2021.
- World Health Organization (WHO). Diabetes (10 November 2021). Available at: https://www.who.int/news-room/fact-sheets/detail/diabetes. Accessed June 06, 2022.
- World Health Organization (WHO). World health statistics 2020: monitoring health for the SDGs, sustainable development goals. World Health Organization. Available at: <u>https://apps.who.int/iris/handle/10665/332070 Accessed</u> April 25, 2021.
- Yaman T, Doğan A. Streptozotosin ile diyabet oluşturulan sıçanlarda meşe palamudu (*Quercus branti Lindl.*) ekstraktların karaciğer ve pankreası koruyucu etkileri. Dicle Üniv Vet Fak Derg. 2016; 1(2):7-15.
- Zhang X, Li Z, Liu D, *et al.* Effects of probucol on hepatic tumor necrosis factor-a, interleukin-6 and adiponectin receptor-2 expression in diabetic rats. J Gastroenterol Hepatol. 2009; 24:1058-1063.
- Zitnik RJ, Zheng T, Elias JA. cAMP inhibition of interleukin-1 induced interleukin-6 production by human lung fibroblasts. Am J Physiol. 1993; 264:253-260.