# Short Communication / Kısa Bilimsel Çalışma A case of monobrachial peromelia in a two years old Holstein cow

## Özlem ÖZMEN

Mehmet Akif Ersoy University, Faculty of Veterinary Medicine, Department of Pathology, Burdur, Turkey.

**Summary:** Peromelia is a severe congenital malformation of the limbs, including absence of the lower part of the extremity. It is one of the rarely observed malformations in animals. Monobrachial peromelia was observed in a male, 2 years old Holstein cow in the right forelimb. The cow examined gross pathologically before and after slaughter. It was clinically healthy and in good body condition. The proximal limb from the shoulder up to the radius and ulna was developed. Normal scapulae, hypoplasic humerus and rudiments of the proximal segments of the radius and ulna were present. Normal skin was covered the bones. The cow has only one forelimb and a marked angulation was observed at the left front limb. There was no other abnormality diagnosed. In this study, monobrachial peromelia was reported by anatomo-pathological method in a two years old cow. This is the first monobrachial peromelia cow report in Turkey.

Keywords: Cow, monobrachial peromelia, pathology.

#### Holstein ırkı iki yaşlı bir danada monobrachial peromelia olgusu

Özet: Peromelia, ekstremitenin alt kısmının olmaması ile karakterize şiddetli bir konjenital anomalidir. Bu anomali hayvanlarda nadir görülür. İki yaşlı, Holstein danada sağ ön bacakta monobrachial peromelia olgusu gözlendi. Dana, kesimden önce ve sonra makropatolojik olarak incelendi. Hayvan klinik olarak sağlıklıydı ve vücut kondüsyonu iyiydi. Omuzdan radius ve ulna'ya kadar proksimal ekstremite şekillenmişti. Normal skapula, hipoplazik humerus ile radius ve ulnanın proksimal bölümleri vardı. Kemiklerin üzeri normal deri ile kaplıydı. Dananın sadece tek bir ön bacağı vardı ve sol ön bacakta belirgin bir eğilme gözlendi. Bunun dışında hiçbir anormallik saptanmadı. Bu çalışmada iki yaşında bir danada monobrachial peromelia olgusu anatomo-patolojik olarak bildirilmiştir. Bu, Türkiye'deki bir danada saptanan ilk monobrachial peromelia raporudur.

Anahtar sözcükler: Dana, monobrachial peromelia, patoloji.

A number of different congenital anomalies are known to occur in domestic cattle (Noh et al., 2003; Newman et al., 1999). Congenital abnormalities may be multiple or may affect single parts of organ systems. Multiple congenital anomalies often occur because the malformation of one part of the body leads directly to the malformation of another part (Camon et al., 1990). Congenital limb reductions are relatively rare anomalies (Gellis, 1971). Anomalies of the limbs include amelia, micromelia, peromelia, polymelia and sirenomelia (Roberts, 1991). Peromelia, a term sometimes used synonymously with hemimelia, has been used to describe a syndrome characterized by agenesis of distal parts of the limbs. Phalanges and parts of the metacarpus or metatarsus on one or more limbs could be lacking in affected animals. Autosomal recessive inheritance is suspected. In isolated cases where the distal limb is absent, it is important to exclude the possibility that the

missing component was accidentally ingested by the dam when she was eating the placenta. This is most likely to occur in goats (Thompson, 2007). There are little reports about peromelia in calves (Smolec et al., 2011; Bahr et al., 2003; Szazados 1980; Rieck, 1976; Hare and Ballantyne, 1958). This is the first peromelia report in a cow in Turkey.

In a male, 2 years old Holstein cow monobrachial peromelia in the right forelimb was observed (Figure 1). Normal mass of muscle and connective tissues were palpated at the thoracal area. No lesion and pain were observed. The normal scapulae, hypoplasic humerus and slight radius ulna bone formations were palpable. During external examination no other abnormality detected. The thorax and ribs had normal constitution. The cow could walk and take food normally. The owner decided to slaughter when the cow becomes 2 years old. The cow examined gross pathologically before and after slaughter.



Figure 1: Gross appearance of the right forelimb peromelia in cow. Şekil 1: Sağ önbacak peromelili dananın görüntüsü.

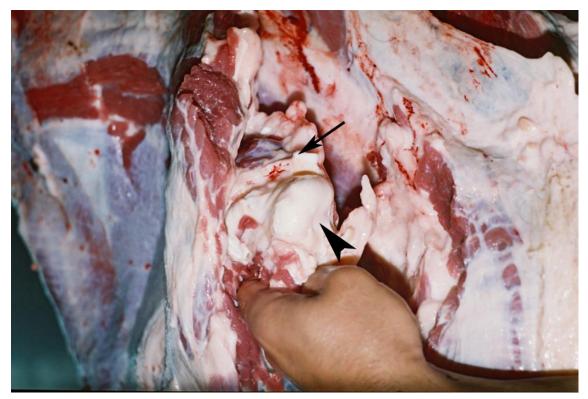

Figure 2: Hypoplastic humerus (arrow) and malformed radius ulna (arrow head) after slaughter. Şekil 2: Kesim sonrası hipoplastic humerus (ok) ve malforme radius ulnanın (ok başı) görünümü.

Postmortem examination revealed the presence of normal scapulae, hypoplasic humerus and a lack of distal leg skeleton (Figure 2). On gross examination after slaughter, all of the internal organs were normal.

A congenital anomaly is defined as an abnormality of structure or function present at birth (Alam et al., 2007). Malformations are structural defects that occur during the embryonic period because of a localized error of development. Congenital defects affect from 0.25 to 3.0 percent of calves. About one-half of the abnormal fetuses are expelled dead or die shortly after birth. In nearly all cases of the defects are visible on examination. Most of the anomalies or defects involve skeletal, muscular and central nervous systems (Roberts, 1991). In this study peromelia was present at birth but the cow survived 2 years until slaughter.

Malformations of the extremities or parts of them are varied in their manifestations, ranging from absence of a single structure to partial or complete absence of the limbs (Lallo et al., 2001). Hemimelia is a congenital abnormality characterized by partial or complete absence of a portion of the normal structures in an extremity (Corbera et al., 2002). Peromelia is a failure of the distal appendicular parts to develop, while phocomelia refers to the absence of proximal appendicular parts. Tibial hemimelia refers to bilateral agenesis or maldevelopment of the tibia and patella (Singh and Tayal, 1996) or it is a developmental abnormality characterized by the lack of limb distal structures (Albarella, 2009) or in other word, is known as congenital amputation since proximally the malformed limb is normally developed while distally it is amputated at different points (Thompson, 2007). In this study the cow was born with an abnormal forelimb. The scapula was normal but humerus hypoplasic and radius - ulna were rudimentary. Because of the absence of the distal part of the leg, the malformation called as peromelia. In contrast a previous study (Mosbah et al., 2012) the cow could stand and live during the two years.

The cause the etiology of many congenital defects are unknown, some of them are inherited. A few congenital defects are known to be causal by genes with incomplete dominance and a few are caused by genes by two or more sets of genes. Many congenital defects are caused by environmental factors. These includes the level of nutrition, excess or shortages of certain nutrients, toxic plants or other toxic substances, infectious diseases and extremes in temperature during pregnancy (Gholap et al., 2014; Thompson 2007; Roberts, 1991; Leipold and Huston, 1983). Because of the cow couldn't examine genetically, the genotype of the animal remains unknown. However, the etiology of the current case was not clearly demonstrated, it may be considered that various genetic and environmental factors related to the congenital anomaly in this calf.

During the embryonic stage of development, limbs arise as a condensation of cells from the lateral plate mesoderm and its ectodermal covering. The limb origin in amniotes develops from the wolffian ridges, which run along the lateral surface of the body (Al-Qattan et al., 1998). In this report no abnormality observed in other organ and tissues.

As a result a case of monobrachial peromelia reported anatomo-pathologically. To the best of author knowledge this is the first peromelia report in a cow in Turkey.

#### References

- 1. Alam MR, Lee JI, Lee HB, Ko JJ, Lee KC, Kim NS (2007): Supernumerary ectopic limbs in Korean indigenous cattle: four case reports. Vet Med (Praha), **52**, 202-206.
- Albarella S, Ciotola F, Dario C, Iannuzzi L, Barbieri V, Peretti V (2009): Chromosome instability in Mediterranean Italian buffaloes affected by limb malformation (transversal hemimelia). Mutagenesis 24, 471–474.
- Al-Qattan, MM, Al-Thunayan A, De Cordier M, Nandagopal N, Pitkanen J (1998): Classification of the mirror hand-multiple hand spectrum. J Hand Surg 23, 534-536.
- Bahr C, Peters M, Distl O (2003): Congenital peromelia in cattle. Tierrarzlitche Prax. Ausgabe G, Grosstiere/ Nutzrtiere. 31, 319-325.
- Camon J, Sabate D, Franch J, Lopez-Bejar MA, Pastor J, Rutlant J, Ordeig J, Degollada E, Verdu J (1990): Associated multiple congenital malformations in domestic animals: Contribution of four cases. Zentralblatt fur Veterinarmedizin, Reihe A, 37, 659-668.
- Corbera JA, Pulido M, Morales M, Juste MC, Gutierrez C (2002): Radiological findings in three cases of paraxial radial hemimelia in goats. J Vet Med Sci 64, 843–845.
- 7. Gellis SS. (1971): Congenital malformations. Notes and comments. Josef Warkany Year Book Medical, Chicago.
- Gholap PN, Kale DS, Sirothia AR (2014): Genetic diseases in cattle: A review. Res J Anim Vet Fish Sci 2, 24-33.
- Hare WCD, Ballantyne JH (1958): Some anatomical observations on a case of monobrachius in the bovine. Can J Vet Med 12, 231-236.
- Lallo MA, Bondan EF, Xavier JG, Fernandes TP, Kolber M, Zanco NA (2001): Bilateral anterior hemimelia in a dog: A case report. In: 26th World Small Animal Veterinary Association (WSAVA) World Congress, Vancouver, British Columbia, Canada. Held on August 8–11.
- 11. Leipold HW, Huston K, Dennis SM (1983): Bovine congenital defects. Adv Vet Sci Comp Med 27, 197-271.
- 12. Mosbah E, Rizk AZ Karrouf GIA, Zaghloul AE (2012): Congenital limb deformities in some farm animals. Proc. of the 5th Animal Wealth Research Conf. in the Middle East and North Africa.

- 13. Newman SJ, Bailey TL, Jones JC, DiGrassie WA, Whittier WD (1999): *Multiple congenital anomalies in calf.* J Vet Diagn Invest, **11**, 368-371.
- Noh DH, Jeong WI, Lee CS, Jung CY, Chung JY, Lee YH, Do SH, An MY, Kwon OD, Williams BH, Jeong KS (2003): Multiple congenital malformations in a Hosltein calf. J Comp Pathol 129, 313-315.
- 15. Rieck GM (1976): Is the abnormality complex with bilateral peromelia of the forelimbs, apodia, faciomaxillary dysplasia including cheilognathouranoschisis, a parallel mutation to the acroteriasis syndrome in the German Simmental? Giessener Beitrage zur Erbpathologie und Zuchthygiene 6, 215-221.
- Roberts SJ (1991): Gestation period, embriyology, teratology. In: Roberts SJ (Ed), Veterinary Obstetrics and Genital Diseases (Theriogenology). David and Charles Inc, North Pomfret.

- 17. Singh AP, Tayal R (1996): *The musculoskeletal system: Congenital defects.* In: RPS Tyagi, JIT Singh, AP Singh, PK Peshin (Eds.), Ruminant surgery: A textbook of the surgical diseases of cattle, buffaloes, camels, sheep and goats. CBS Publishers and Distributors, New Delhi.
- Szazados I (1980): Peromelia (foreleg defect) in a bull. Magyar Allatorvosok Lapja 35, 316-317.
- 19. **Thompson K.** (2007): *Jubb, Kennedy and Palmer's Pathology of Domestic Animals.* Volume I. Saunders Elsevier, Philadelphia.

Geliş tarihi: 17.06.2014 / Kabul tarihi: 28.11.2014

### Address for correspondence:

Prof. Dr. Özlem Özmen Mehmet Akif Ersoy University, Faculty of Veterinary Medicine, Department of Pathology, Istiklal Yerleskesi, 15030 Burdur, Turkey e- mail: ozlemozmen@mehmetakif.edu.tr